

# Ultrasound-Guided Peripheral Intravenous Line Placement: A Narrative Review of Evidence-based Best Practices

Michael Gottlieb, MD, RDMS

Rush University Medical Center, Department of Emergency Medicine, Chicago, Illinois

Tina Sundaram, MD, MS

Dallas Holladay, DO

Damali Nakitende, MD, RDMS

Section Editor: Laleh Gharahbaghian, MD

Submission history: Submitted April 18, 2017; Revision received July 12, 2017; Accepted July 10, 2017

Electronically published September 11, 2017

Full text available through open access at [http://escholarship.org/uc/uciem\\_westjem](http://escholarship.org/uc/uciem_westjem)

DOI: 10.5811/westjem.2017.7.34610

Peripheral intravenous line placement is a common procedure in emergency medicine. Ultrasound guidance has been demonstrated to improve success rates, as well as decrease complications and pain. This paper provides a narrative review of the literature focusing on best practices and techniques to improve performance with this procedure. We provide an evidence-based discussion of preparation for the procedure, vein and catheter selection, multiple techniques for placement, and line confirmation. [West J Emerg Med. 2017;18(6)1047-1054.]

---

## BACKGROUND

After the first reported use of ultrasound for real-time central venous catheter (CVC) insertion was reported in 1984,<sup>1</sup> ultrasound-guidance progressively became the standard approach for placement, particularly when cannulating the internal jugular vein.<sup>2,3</sup> When used for CVC insertion, ultrasound guidance has led to increased placement success, decreased complication rates, and decreased insertion times.<sup>4</sup> As ultrasound technology and training have improved, researchers have studied whether the benefits of ultrasound in central venous access would translate to peripheral intravenous line (PIV) placement.

Peripheral intravenous access is the most commonly performed procedure in the emergency department (ED), with 150-200 million PIVs placed annually in North America.<sup>5,6</sup> Unfortunately, diseases frequently encountered in the ED, such as diabetes, intravenous drug abuse, and sickle cell disease, are often associated with difficulty of PIV placement.<sup>5,7</sup> Studies have demonstrated that as many as 8-23% of ED patients meet criteria for difficult venous access.<sup>5,8</sup> Historically, these patients have frequently required “rescue” techniques, such as the placement of an external jugular line or CVC insertion when PIVs could not be obtained by landmark guidance. However, CVCs are associated with much more serious complications when compared to PIVs.<sup>9,10</sup> Complications associated with CVC placement include infections, hemothorax, pneumothorax, arterial puncture, and hematoma formation.<sup>9</sup> Several studies have found that the

incorporation of ultrasound-guided PIV can reduce the need for CVC placement in up to 80% of patients.<sup>11-14</sup>

Multiple studies of ultrasound-guided versus landmark-based PIV insertion have demonstrated that the use of ultrasound improves placement success, with the most pronounced effects occurring in those with difficult access.<sup>15-25</sup> While many PIV placements may not necessitate ultrasound, a significant number of patients may benefit from this approach by either reducing the number of PIV attempts or preventing the need for CVC insertion. Therefore, it is important that all providers be comfortable with this application.

This paper provides a narrative review of the literature on all components of ultrasound-guided PIV placement from preparation to confirmation with a focus on best practices and techniques for improved performance with this procedure.

## CRITICAL APPRAISAL OF THE LITERATURE

We performed a search of PubMed for articles published from inception to June 16, 2017. Keywords included “ultrasound,” “peripheral line,” “peripheral iv,” “venous access,” and “vascular access.” Bibliographies of all relevant articles were reviewed for additional studies. The search yielded 2,620 articles, of which 65 articles were deemed to be relevant for inclusion in this review. When supporting data was not available, recommendations were made based upon the authors’ combined experience and opinions.

## PREPARATION

Prior to beginning the procedure, all appropriate supplies should be gathered and any relevant contraindications should be evaluated (e.g., hemodialysis fistula, history of ipsilateral mastectomy or lymph node dissection, etc.). Similar to blind PIV placement, it is beneficial to ask the patient which arm has had a higher rate of successful cannulation in the past. It is important to recognize that there are innate risks related to peripheral vascular access with or without the use of ultrasound. These include infection, bleeding, and damage to adjacent structures (e.g., arteries and nerves). In a study performed by Adhikari et al., there was no increase in infection rates in ultrasound-guided peripheral lines when compared to traditionally placed peripheral lines.<sup>26</sup>

Frazer et al. demonstrated that methicillin-resistant *Staphylococcus aureus* (MRSA) and other clinically-significant organisms were effectively eliminated from the transducer with the use of a quaternary ammonia-based germicidal wipe.<sup>27</sup> Although chemical disinfectants have been shown to decrease the spread of pathogens, several barrier methods including probe covers and adhesive films (e.g., 3M Tegaderm™) are frequently used to further decrease infection risk. Current data is limited on the efficacy of adhesive films for decreasing the risk of infection, and further studies are needed.<sup>28</sup> Caution should be used with the application of an adhesive barrier, as some manufacturers recommend against its use based upon concern that it may damage the ultrasound probe's protective membrane.

To perform the procedure, several supplies are needed. These include a tourniquet, alcohol pads, gauze, normal saline flushes, PIV tubing, PIV catheters, adhesive to secure the line after placement, and sterile ultrasound transmission gel (or alternate sterile gel that can transmit ultrasound waves). The ultrasound machine should be placed on the contralateral side of the bed so that it is in the direct line of sight for the provider. Given the potential for infection transmission, it is important to use sterile ultrasound gel or lubricant during placement.<sup>29</sup> If available, guidewire-based catheters can be used to increase success of catheter advancement after the vessel is cannulated.<sup>30</sup> When applying the tourniquet, it should be applied as close to the axilla as possible to increase the degree of venodilation present. Sometimes the addition of a second tourniquet or a blood pressure cuff inflated to 150 mm Hg may be needed to ensure sufficient venous distension.<sup>31</sup>

## BEST PRACTICE RECOMMENDATIONS

1. Standard PIV placement and cleaning procedures should be followed. Sterile ultrasound gel should be used during placement.
2. There is limited evidence with respect to the benefit of probe covers and adhesive barriers. Manufacturer recommendations should be followed when using adhesive barriers.

## VEIN CHARACTERISTICS

The first step in placing an ultrasound-guided PIV is to find an appropriate vein to cannulate. With ultrasound guidance, the vein should initially be evaluated by using the probe to apply gentle pressure directly over the vessel (Figure 1, Video 1). Because both arteries and veins will collapse if significant pressure is applied, it is important to apply a small amount of pressure first to assess for pulsatility. If a vein has been confirmed by the above techniques, the provider should then apply full pressure to ensure that no clot is present within the vessel lumen. Providers may also use either color flow or pulsed wave Doppler to verify that the vessel in question is a vein and not an artery (Figure 2, Video 2). Once confirmed, proximal augmentation may be performed to assess for proximal clots that may prevent successful use of the PIV line. To perform proximal augmentation, the provider or patient should squeeze the arm proximal to the proposed PIV insertion site and evaluate for backflow of blood through the vein using color flow Doppler. If the flow is compromised, a different vein should be selected for cannulation. It is important to note that no studies have formally evaluated whether this technique aids in PIV insertion.

The vein should also be measured with respect to both the diameter and depth from the skin surface. Studies have demonstrated that moderate-depth vessels (0.3-1.5 cm from the surface) are significantly easier to cannulate than vessels that are less than 0.3 cm or greater than 1.5 cm from the surface.<sup>32,33</sup> Additionally, Witting et al. demonstrated that vessels greater than 0.4 cm in diameter had a much higher success rate than those less than 0.4 cm in diameter.<sup>33</sup> While vessel diameter has



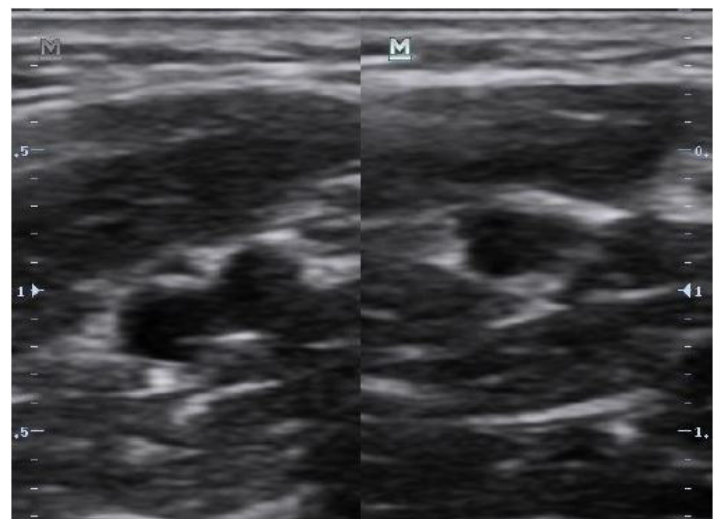

**Figure 1.** Differentiation of vein from artery using compression. The left image demonstrates both artery and vein. The right image demonstrates only an artery.



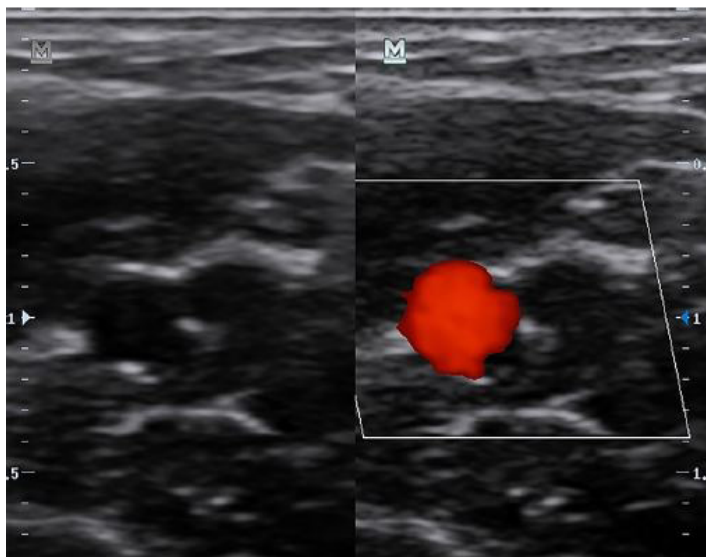

**Figure 2.** Differentiation of vein from artery using color flow. The right image demonstrates pulsations from the artery.

not been associated with length of PIV sustainability, vessels less than 1.2 cm from the surface have been correlated with significantly longer sustainability of the PIV.<sup>34</sup> These studies suggest that larger vessels closer to the surface will have the best chance of successful, continued access.

After measuring the diameter and depth of the vein, its course should then be traced with ultrasound to identify the path of the vessel in both short and long axis. Short axis will allow the vessel to be traced in order to identify the direction of the vein and ensure that it remains straight. Long axis will allow for assessment of the presence of valves in close proximity to where the catheter will be placed.<sup>14</sup> The vessel can be externally marked at the beginning and end of the anticipated catheterization path to assist in following the track of the vessel. However, external marking has not been shown to improve success rates.<sup>35</sup>

When choosing a catheter length, shorter catheters have been demonstrated to have a faster time to cannulation than longer catheters.<sup>36</sup> However, longer catheters have a lower risk of catheter failure.<sup>36</sup> Shorter catheters may not have a

sufficient length within the actual vessel lumen, thus leading to easier catheter dislodgement and early failure of the PIV.<sup>11</sup> Longer catheters will allow a greater length of tubing to be within the vessel lumen, which should maintain the catheter within the vessel regardless of patient movement.

When determining which catheter length is necessary, one must consider the total distance that the catheter will travel to enter the vein, rather than just the distance from the vein to the skin surface. This distance is determined using the Pythagorean theorem. Assuming a depth of 1.0 cm with needle insertion at a 45-degree angle, so that the site of the vessel entry is 1.0 cm past the site of skin entry, the provider would actually need to travel 1.4 cm to reach the vein. Based upon existing PIV lengths, the provider should use a catheter that is 2.5 cm or longer to ensure that at least 1 cm of the catheter is securely within the vein.<sup>11</sup> The table provides a list of recommended catheter lengths based upon the distance from the skin surface to the vein. Of note, if the provider uses a shallower angle, a longer catheter length may be required. For example, if the same vein is 1.0 cm deep and a 30-degree angle is used, the distance to the vein will be 2.2 cm and a longer PIV would be required than in the first example.

There are several options for vein selection when placing an ultrasound-guided PIV. Often, providers use the basilic or deep brachial veins. The basilic vein offers the advantage of being more superficial and separated from the surrounding arteries and nerves. The deep brachial is almost universally present, but is much deeper and in close proximity to the artery and nerve. Consequently, when cannulating the deep brachial vessel, it is important to ensure that sufficient catheter is within the vein and advise patients to minimize arm movements after placement. One study demonstrated that the basilic vein was associated with an improved success rate compared with the deep brachial.<sup>37</sup> Another study found a significantly higher rate of extravasation in deep brachial veins than in other antecubital veins.<sup>38</sup> While the focus is often on upper-extremity veins, providers should also consider lower-extremity veins, such as the saphenous vein, which is relatively superficial and separated from surrounding nerves and arteries.<sup>39</sup>

Newer studies have suggested performing ultrasound-guided cannulation of the internal jugular vein using a peripheral intravenous catheter in patients with very limited access.<sup>40-44</sup>

**Table.** Recommended catheter lengths based upon depth of vein using a 45-degree insertion angle.

Depth of vein in cm	Horizontal distance from the vein for insertion in cm	Total distance to vein in cm	Recommended catheter length in cm (in)
0.5	0.5	0.7	1.9 (0.75)
1.0	1.0	1.4	2.5 (1.0)
1.5	1.5	2.1	3.12 (1.25)
2.0	2.0	2.8	4.4 (1.75)

While sterile technique (including sterile gloves and a probe cover) is recommended, the catheter is typically treated as a peripheral line after placement. This line has been suggested to be superior to central venous access due to speed of placement and lower risk of complications (e.g., needle injury, catheter malposition, etc.).<sup>40-44</sup> However, the peripheral internal jugular (PIJ) line also carries inherent risks. Given the proximity to central access, providers must be careful to avoid introducing an infection into the central bloodstream. Therefore, a bio-occlusive dressing should be used, and it is not recommended to perform wire exchange through the PIJ to convert it into a central line.<sup>41</sup> Similar to other PIV, infiltration is a risk with the PIJ and an appropriate catheter length should be chosen to reduce this risk.<sup>41</sup>

### BEST PRACTICE RECOMMENDATIONS

1. Multiple techniques have been used to select a vein for cannulation. The authors recommend vessel compression as the primary technique with color flow Doppler, pulse wave Doppler, or proximal augmentation as supplemental techniques.
2. Veins should be selected that are 0.3-1.5 cm from the skin surface with a diameter greater than 0.4 cm.
3. Catheter length should be selected based upon anticipated distance to the vein to ensure that a sufficient portion of the catheter will remain in the vessel.
4. The deep brachial vein has a higher failure rate and should be avoided when more superficial veins are available.

5. There is limited evidence supporting the ultrasound-guided peripheral internal jugular vein line. Further studies are needed before routine use.

### TECHNIQUE

The most common technique used for the placement of an ultrasound-guided PIV is the short-axis (e.g., transverse or out-of-plane) approach. In this view, the vein will be visualized in cross-section and the needle followed until it enters the vein. With this approach, it is essential that the transducer be advanced in sync with the needle tip, as both the needle tip and shaft may appear similar (Figure 3). While the short-axis approach has been suggested to be faster and easier than the long-axis approach (particularly among more novice sonographers), it may be associated with increased risk of injury to the posterior vessel wall.<sup>45-47</sup>

The second most common technique is the long-axis (e.g., in-plane) technique. With this approach, the entire length of the vessel and needle will be visualized (Figure 4). Prior to inserting the needle, one must ensure that the entire length of the vessel is visualized. In the long-axis view, veins may appear similar to arteries. Therefore, prior to needle insertion, one should confirm that the visualized vessel is a vein, using one of the aforementioned techniques. When advancing the needle, it is important that both the needle and vessel remain in the same plane. Because of this, it can be challenging for some sonographers to perform in real patients. The advantage



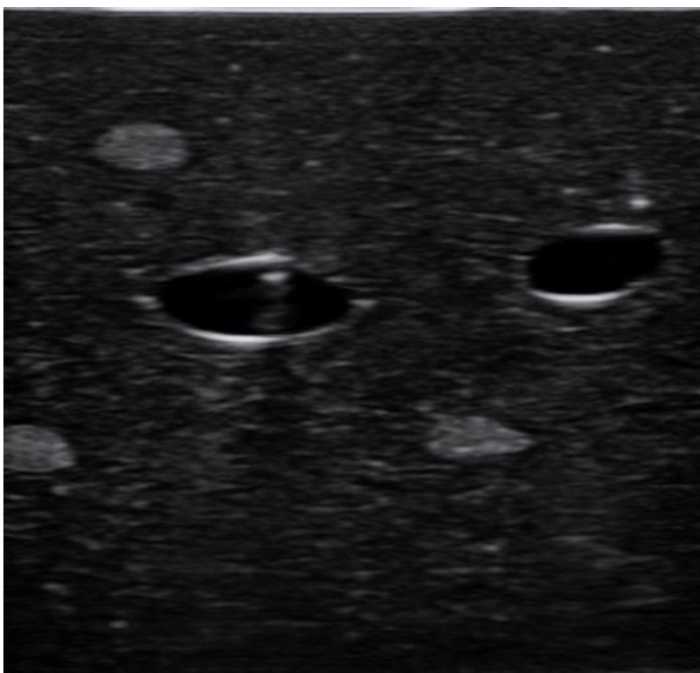

**Figure 3A.** Ultrasound image of needle shaft in short axis on a phantom model.



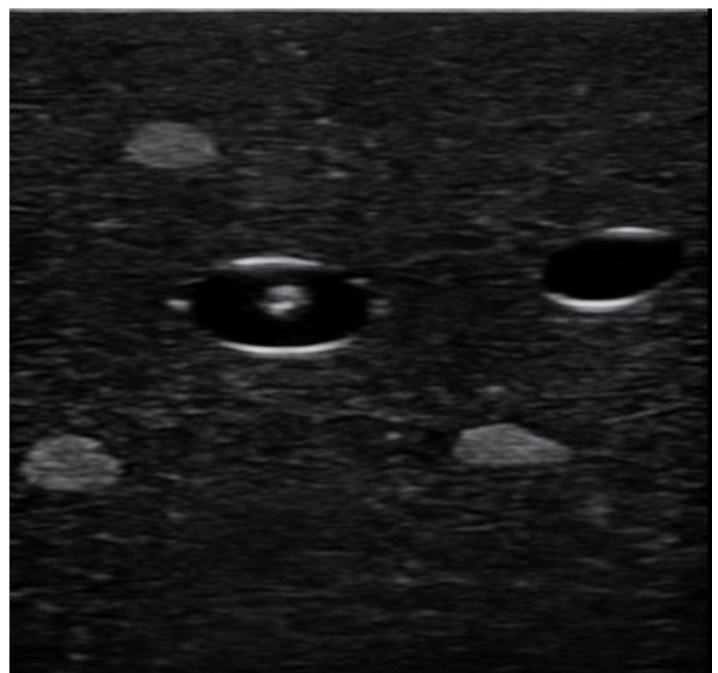

**Figure 3B.** Ultrasound image of needle tip in short axis on a phantom model. Note that the needle tip is slightly more echogenic than the needle shaft.



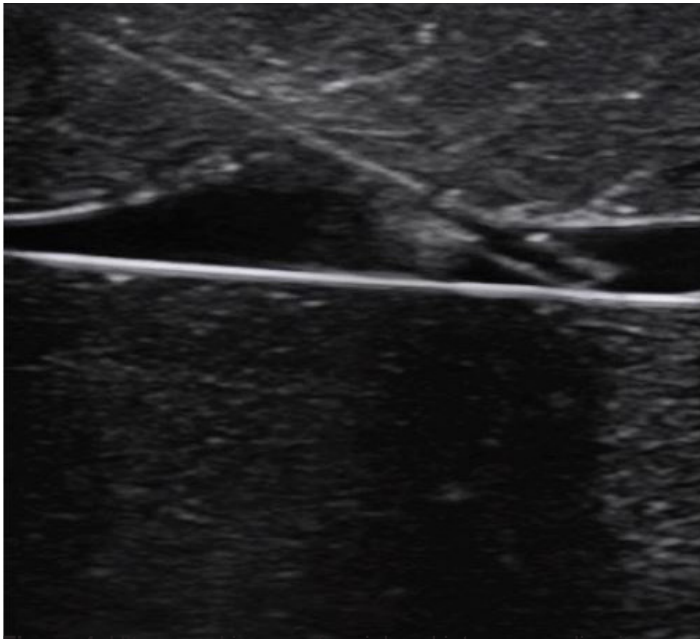

**Figure 4.** Ultrasound image of peripheral intravenous line in long-axis orientation on a phantom model.

of this technique is that the entire needle is visualized, thereby reducing the risk of posterior wall injury, while ensuring that sufficient length of catheter has entered the vein for successful advancement.

A newer technique derived from the central line literature is the oblique approach.<sup>48-50</sup> This is considered by some to be the best of both approaches.<sup>48-50</sup> This technique involves obtaining the short-axis view and then rotating the transducer 45 degrees into an oblique angle to increase the surface area (and, consequently, the visualization) of the needle. The user benefits from the ability to better visualize the location of the needle with respect to nearby structures, while also having improved needle visualization. Further studies are needed to assess this in PIV placement prior to routine use.

While novice sonographers often prefer the short-axis approach, the long-axis approach allows better needle tip visualization and less risk of posterior wall puncture.<sup>45-47,51</sup> Long axis is similarly favored in techniques such as nerve blocks, where accuracy of the needle tip carries similar importance.<sup>52</sup> To minimize damage to surrounding structures, the authors recommend identifying vessels in the short axis and then converting to long axis for needle insertion.

Regardless of which technique is used, it is important to avoid accidental compression of the vein during the placement attempt. As patients are often intravascularly depleted and veins are easily compressible, small amounts of pressure may compress or collapse the vein, making cannulation more difficult. This can be avoided by using the palm of the hand or an extended finger to apply pressure and stabilize the hand at a more distant location (Figure 5).

Another common challenge is advancement of the catheter in the short-axis approach. While providers can often obtain initial vessel access with the needle, subsequent threading of the catheter can pose problems. After entering the vessel, the provider should lower the angle of the needle and advance further, while keeping the needle tip in the center of the vessel on ultrasound (Figure 3B). This should be continued, alternating probe and catheter advancement while progressively lowering the angle of the catheter, until the entire length of the catheter is in the vessel and the catheter hub is abutting the skin (Video 3). Using this technique ensures that the maximal length of the catheter is safely inside the vessel, reducing the risk of catheter misplacement or dislodgement.<sup>53</sup>

An additional strategy is to use the Seldinger technique.<sup>54-57</sup> This technique is commonly used for central venous and arterial lines, though not commonly used for peripheral veins. Mahler et al. demonstrated high success rates using this modality in an ED setting.<sup>56</sup> In cases where a longer catheter with a guidewire is not available, Mills et al. describe a different technique by which initial access is obtained and then the PIV is replaced with a longer, more sustainable PIV, using a guidewire for catheter exchange.<sup>57</sup>

#### BEST PRACTICE RECOMMENDATIONS

1. The long-axis approach should be used, when possible, to reduce the risk of posterior vessel wall injury.
2. The authors recommend avoiding compression of the vein by applying pressure distally with the palm or fifth finger.



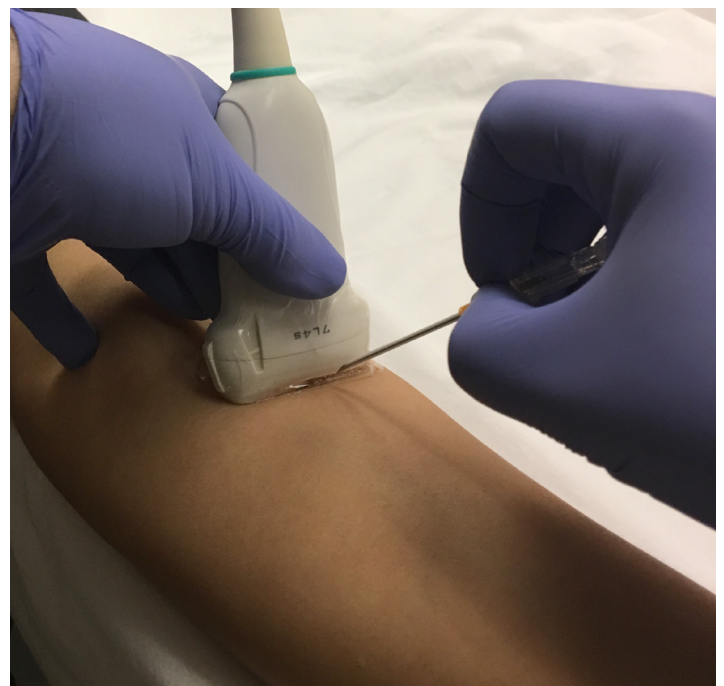

**Figure 5.** Ideal hand position for ultrasound-guided peripheral intravenous line placement.

3. The Seldinger technique may be used to facilitate placement.

### CONFIRMATION

Once the PIV has been fully advanced, it is important to confirm placement. While many providers rely upon blood return and the ability to inject saline without palpable soft tissue swelling, ultrasound may be a valuable adjunct for confirming placement. One technique for confirming placement is to visualize the catheter in long axis, ensuring that the entire length of the catheter is within the vessel. This can be further assessed by infusing 5-10 mL of normal saline and visualizing the bubbles appearing within the vessel (e.g. “saline flush test”) (Video 4).<sup>58-61</sup> Color flow can also be added to enhance visualization (Figure 6, Video 5).

### BEST PRACTICE RECOMMENDATIONS

1. Placement may be confirmed by using the ultrasound to visualize the entire length of the catheter within the vessel.
2. Normal saline solution may be infused to further assess proper PIV placement.

### CHALLENGES AND LIMITATIONS

As with most ultrasound procedures, there is operator variability in skill sets. Currently, there is no consensus on the number of observed placements required to determine competency, with studies ranging from 5 - 25 attempts.<sup>14, 62-66</sup> Witting et al. found that providers who had placed more than 20 ultrasound-guided PIV had higher success rates than those who had placed less than 20.<sup>33</sup> More data is needed to determine the number of ultrasound-guided PIVs to become competent in this modality.



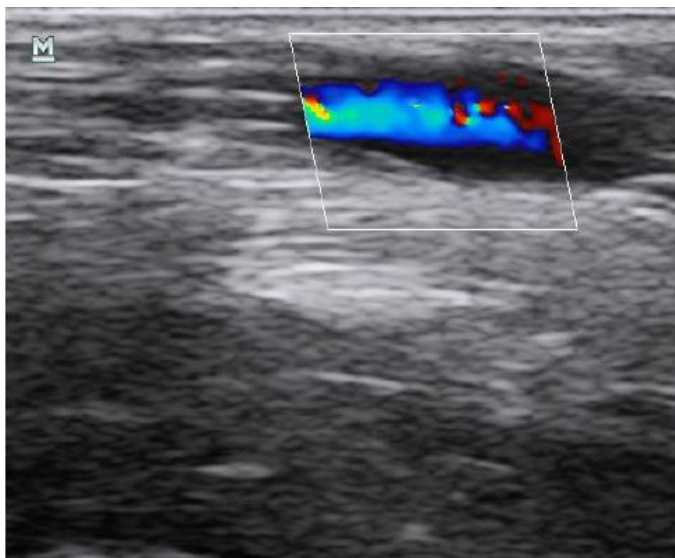

**Figure 6.** Positive “saline flush test” with color flow Doppler.

Additionally, similar to blind PIVs, if there is insufficient or minimal catheter within the vessel lumen, it may dislodge with arm movements, resulting in loss of venous access and extravasation of infused solution. This risk can be reduced by using longer PIVs and advancing the entire length of the PIV under ultrasound guidance, as discussed above. Finally, one should make sure to properly clean all involved areas and maintain sterility throughout the procedure. While studies have demonstrated no increased infection risks with the use of ultrasound, the addition of the ultrasound machine provides a further potential source for infection if not properly cleaned.

### CONCLUSION

This paper provides a review of the existing data on ultrasound-guided PIV placement combined with suggestions to enhance successful placement and confirmation. After reading this paper, it is the authors’ intention that the reader will have new strategies and troubleshooting techniques for his or her next ultrasound-guided PIV attempt.

### ACKNOWLEDGMENTS

The authors would like to thank Dr. Pranali Kordia and Dr. Asad Nazir for their assistance with the included figures.

**Video 1.** Ultrasound video demonstrating vein compression.

**Video 2.** Ultrasound video demonstrating the use of color Doppler to differentiate a vein from an artery.

**Video 3.** Ultrasound video demonstrating needle advancement into a vein in an ultrasound phantom model.

**Video 4.** Ultrasound video demonstrating a positive saline flush test.

**Video 5.** Ultrasound video demonstrating a positive saline flush test with color Doppler.

---

*Address for Correspondence:* Michael Gottlieb, MD, RDMS, Rush University Medical Center, Department of Emergency Medicine, 1750 West Harrison Street, Suite 108 Kellogg, Chicago, IL 60612. Email: michaelgottliebmd@gmail.com.

*Conflicts of Interest:* By the WestJEM article submission agreement, all authors are required to disclose all affiliations, funding sources and financial or management relationships that could be perceived as potential sources of bias. No author has professional or financial relationships with any companies that are relevant to this study. There are no conflicts of interest or sources of funding to declare.

*Copyright:* © 2017 Gottlieb et al. This is an open access article distributed in accordance with the terms of the Creative Commons Attribution (CC BY 4.0) License. See: <http://creativecommons.org/licenses/by/4.0/>

---

## REFERENCES

1. Legler D, Nugent M. Doppler localization of the internal jugular vein facilitates central venous cannulation. *Anesthesiology*. 1984;60(5):481-2.
2. Rothschild JM. Ultrasound guidance of central vein catheterization. Evidence Report/Technology Assessment No 43. Making Health Care Safer A critical Analysis of Patient Safety Practices. *AHRQ*. 2001;43:245–53.
3. Brass P, Hellmich M, Kolodziej L, et al. Ultrasound guidance versus anatomical landmarks for internal jugular vein catheterization. *Cochrane Database Syst Rev*. 2015;1:CD006962.
4. Leung J, Duffy M, Finckh A. Real-Time ultrasonographically-guided Internal jugular vein catheterization in the emergency department increases success rates and reduces complications: a randomized, prospective study. *Ann Emerg Med*. 2006;48(5):540-7.
5. Fields JM, Piela NE, Au AK, et al. Risk factors associated with difficult venous access in adult ED patients. *Am J Emerg Med*. 2014;32(10):1179-82.
6. Alexandrou E. The One Million Global Catheters PIVC worldwide prevalence study. *Br J Nurs*. 2014;23(8):S16-7.
7. Brannam L, Blaivas M, Lyon M, et al. Emergency nurses' utilization of ultrasound guidance for placement of peripheral intravenous lines in difficult-access patients. *Acad Emerg Med*. 2004;11(12):1361-3.
8. Jacobson AF, Winslow EH. Variables influencing intravenous catheter insertion difficulty and failure: an analysis of 339 intravenous catheter insertions. *Heart Lung*. 2005;34(5):345-59.
9. McGee DC, Gould MK. Preventing complications of central venous catheterization. *N Engl J Med*. 2003;348(12):1123-33.
10. Trick WE, Miranda J, Evans AT, et al. Prospective cohort study of central venous catheters among internal medicine ward patients. *Am J Infect Control*. 2006;34(10):636-41.
11. Dargin JM, Rebholz CM, Lowenstein RA, et al. Ultrasonography-guided peripheral intravenous catheter survival in ED patients with difficult access. *Am J Emerg Med*. 2010;28(1):1-7.
12. Au AK, Rotte MJ, Grzybowski RJ, et al. Decrease in central venous catheter placement due to use of ultrasound guidance for peripheral intravenous catheters. *Am J Emerg Med*. 2012;30(9):1950-4.
13. Shokoohi H, Boniface K, McCarthy M, et al. Ultrasound-guided peripheral intravenous access program is associated with a marked reduction in central venous catheter use in noncritically ill emergency department patients. *Ann Emerg Med*. 2013 Feb;61(2):198-203.
14. Duran-Gehring P, Bryant L, Reynolds JA, et al. Ultrasound-guided peripheral intravenous catheter training results in physician-level success for emergency department technicians. *J Ultrasound Med*. 2016;35(11):2343-52.
15. Keyes LE, Frazee BW, Snoey ER, et al. Ultrasound-guided brachial and basilic vein cannulation in emergency department patients with difficult intravenous access. *Ann Emerg Med*. 1999;34(6):711-4.
16. Costantino TG, Parikh AK, Satz WA, et al. Ultrasonography-guided peripheral intravenous access versus traditional approaches in patients with difficult intravenous access. *Ann Emerg Med*. 2005;46(5):456-61.
17. Bauman M, Braude D, Crandall C. Ultrasound-guidance vs. standard technique in difficult vascular access patients by ED technicians. *Am J Emerg Med*. 2009;27(2):135-40.
18. Doniger SJ, Ishimine P, Fox JC, et al. Randomized controlled trial of ultrasound-guided peripheral intravenous catheter placement versus traditional techniques in difficult-access pediatric patients. *Pediatr Emerg Care*. 2009;25(3):154-9.
19. Kerforne T, Petitpas F, Frasca D, et al. Ultrasound-guided peripheral venous access in severely ill patients with suspected difficult vascular puncture. *Chest*. 2012;141(1):279-80.
20. Benkhadra M, Collignon M, Fournel I, et al. Ultrasound guidance allows faster peripheral IV cannulation in children under 3 years of age with difficult venous access: a prospective randomized study. *Paediatr Anaesth*. 2012;22(5):449-54.
21. Egan G, Healy D, O'Neill H, et al. Ultrasound guidance for difficult peripheral venous access: systematic review and meta-analysis. *Emerg Med J*. 2013;30(7):521-6.
22. Heinrichs J, Fritze Z, Vandermeer B, et al. Ultrasonographically guided peripheral intravenous cannulation of children and adults: a systematic review and meta-analysis. *Ann Emerg Med*. 2013;61(4):444-54.e1.
23. Vitto MJ, Myers M, Vitto CM, et al. Perceived difficulty and success rate of standard versus ultrasound-guided peripheral intravenous cannulation in a novice study group: a randomized crossover trial. *J Ultrasound Med*. 2016;35(5):895-8.
24. Stolz LA, Stolz U, Howe C, et al. Ultrasound-guided peripheral venous access: a meta-analysis and systematic review. *J Vasc Access*. 2015;16(4):321-6.
25. McCarthy ML, Shokoohi H, Boniface KS, et al. Ultrasonography versus landmark for peripheral intravenous cannulation: a randomized controlled trial. *Ann Emerg Med*. 2016;68(1):10-8.
26. Adhikari S, Blaivas M, Morrison D, et al. Comparison of infection rates among ultrasound-guided versus traditionally placed peripheral intravenous lines. *J Ultrasound Med*. 2010;29(5):741-7.
27. Frazee BW, Fahimi J, Lambert L, et al. Emergency department ultrasonographic probe contamination and experimental model of probe disinfection. *Ann Emerg Med*. 2011;58(1):56-63.
28. Shokoohi H, Armstrong P, Tansek R. Emergency department ultrasound probe infection control: challenges and solutions. *Open Access Emerg Med*. 2015;7:1–9.
29. Oleszkowicz SC, Chittick P, Russo V, et al. Infections associated with use of ultrasound transmission gel: proposed guidelines to minimize risk. *Infect Control Hosp Epidemiol*. 2012;33(12):1235-7.
30. Meyer P, Cronier P, Rousseau H, et al. Difficult peripheral venous access: clinical evaluation of a catheter inserted with the Seldinger method under ultrasound guidance. *J Crit Care*. 2014;29(5):823-7.
31. Kule A, Hang B, Bahl A. Preventing the collapse of a peripheral vein during cannulation: an evaluation of various tourniquet techniques on vein compressibility. *J Emerg Med*. 2014;46(5):659-66.
32. Panebianco NL, Fredette JM, Szlyd D, et al. What you see (sonographically) is what you get: vein and patient characteristics associated with successful ultrasound-guided peripheral intravenous placement in patients with difficult access. *Acad Emerg Med*.

- 2009;16(12):1298–1303.
33. Witting M, Schenkel S, Lawner B, et al. Effects of vein width and depth on ultrasound-guided peripheral intravenous success rates. *J Emerg Med.* 2010;39(1):70-5.
  34. Fields MJ, Dean AJ, Todman RW, et al. The effect of vessel depth, diameter, and location on ultrasound-guided peripheral intravenous catheter longevity. *Am J Emerg Med.* 2012;30(7):1134–40.
  35. Resnick JR, Cydulka RK, Donato J, et al. Success of ultrasound-guided peripheral intravenous access with skin marking. *Acad Emerg Med.* 2008;15(8):723-30.
  36. Elia F, Ferrari G, Molino P, et al. Standard-length catheters vs long catheters in ultrasound-guided peripheral vein cannulation. *Am J Emerg Med.* 2012;30(5):712–16.
  37. Chinnock B, Thornton S, Hendey GW. Predictors of success in nurse-performed ultrasound-guided cannulation. *J Emerg Med.* 2007;33(4):401-5.
  38. Hardie AD, Kereshi B. Incidence of intravenous contrast extravasation: increased risk for patients with deep brachial catheter placement from the emergency department. *Emerg Radiol.* 2014;21(3):235-8.
  39. Riera A, Langhan M, Northrup V, et al. Remember the saphenous: ultrasound evaluation and intravenous site selection of peripheral veins in young children. *Pediatr Emerg Care.* 2011;27(12):1121-5.
  40. Zwank MD. Ultrasound-guided catheter-over-needle internal jugular vein catheterization. *Am J Emerg Med.* 2012;30(2):372-3.
  41. Teismann NA, Knight RS, Rehrer M, et al. The ultrasound-guided “peripheral IJ”: internal jugular vein catheterization using a standard intravenous catheter. *J Emerg Med.* 2013;44(1):150-4.
  42. Butterfield M, Abdelghani R, Mohamad M, et al. Using ultrasound-guided peripheral catheterization of the internal jugular vein in patients with difficult peripheral access. *Am J Ther.* 2015 Oct 8. [Epub ahead of print].
  43. Ash AJ, Raio C. Seldinger Technique for Placement of “peripheral” internal jugular line: novel approach for emergent vascular access. *West J Emerg Med.* 2016;17(1):81-3.
  44. Kiefer D, Keller SM, Weekes A. Prospective evaluation of ultrasound-guided short catheter placement in internal jugular veins of difficult venous access patients. *Am J Emerg Med.* 2016;34(3):578-81.
  45. Blaivas M, Brannam L, Fernandez E. Short-axis versus long-axis approaches for teaching ultrasound-guided vascular access on a new inanimate model. *Acad Emerg Med.* 2003;10(12):1307-11.
  46. Stone MB, Moon C, Sutijono D, et al. Needle tip visualization during ultrasound-guided vascular access: short-axis vs long-axis approach. *Am J Emerg Med.* 2010;28(3):343-7.
  47. Mahler SA, Wang H, Lester C, et al. Short- vs long-axis approach to ultrasound-guided peripheral intravenous access: a prospective randomized study. *Am J Emerg Med.* 2011;29(9):1194–7.
  48. Phelan M, Hagerty D. The oblique view: an alternative approach for ultrasound-guided central line placement. *J Emerg Med.* 2009;37(4):403-8.
  49. Dilisio R, Mittnacht AJ. The “medial-oblique” approach to ultrasound-guided central venous cannulation—maximize the view, minimize the risk. *J Cardiothorac Vasc Anesth.* 2012;26(6):982-4.
  50. Wilson JG, Berona KM, Stein JC, et al. Oblique-axis vs. short-axis view in ultrasound-guided central venous catheterization. *J Emerg Med.* 2014;47(1):45-50.
  51. Sierzenski P, Polan DL, Baty G, et al. Junior emergency medicine residents demonstrate improved accuracy for the identification of a central venous needle-tip with a long-axis ultrasound transducer orientation. *Ann Emerg Med.* 2008;52(4):S50.
  52. Blaivas M, Adhikari S, Lander L. A prospective comparison of procedural sedation and ultrasound-guided interscalene nerve block for shoulder reduction in the emergency department. *Acad Emerg Med.* 2011;18(9):922-7.
  53. Sandhu NP, Sidhu DS. Mid-arm approach to basilic and cephalic vein cannulation using ultrasound guidance. *Br J Anaesth.* 2004;93(2):292-4.
  54. Cone BP, Gottlieb M, Krass L, et al. The county walk technique: an advancement of standard peripheral intravenous angiocatheter placement under ultrasonographic guidance. *Acad Emerg Med.* 2015;22(Suppl S1):S438.
  55. Stone BA. Ultrasound guidance for peripheral venous access: a simplified seldinger technique. *Anesthesiology.* 2007;106(1):195.
  56. Mahler SA, Wang H, Lester C, et al. Ultrasound-guided peripheral intravenous access in the emergency department using a modified Seldinger technique. *J Emerg Med.* 2010;39(3):325-9.
  57. Mills CN, Liebmann O, Stone MB, et al. Ultrasonographically guided insertion of a 15-cm catheter into the deep brachial or basilic vein in patients with difficult intravenous access. *Ann Emerg Med.* 2007;50(1):68-72.
  58. Weekes AJ, Johnson DA, Keller SM, et al. Central vascular catheter placement evaluation using saline flush and bedside echocardiography. *Acad Emerg Med.* 2014;21(1):65-72.
  59. Duran-Gehring PE, Guirgis FW, McKee KC, et al. The bubble study: ultrasound confirmation of central venous catheter placement. *Am J Emerg Med.* 2015;33(3):315-9.
  60. Gekle R, Dubensky L, Haddad S, et al. Saline flush test: can bedside sonography replace conventional radiography for confirmation of above-the-diaphragm central venous catheter placement? *J Ultrasound Med.* 2015;34(7):1295-9.
  61. Weekes AJ, Keller SM, Efuno B, et al. Prospective comparison of ultrasound and CXR for confirmation of central vascular catheter placement. *Emerg Med J.* 2016;33(3):176-80.
  62. White A, Lopez F, Stone P. Developing and sustaining an ultrasound-guided peripheral intravenous access program for emergency nurses. *Adv Emerg Nurs J.* 2010;32:173–88.
  63. Miles G, Salcedo A, Spear D. Implementation of a successful registered nurse peripheral ultrasound-guided intravenous catheter program in an emergency department. *J Emerg Nurs.* 2012;38:353–6.
  64. Moore C. An emergency department nurse-driven ultrasound-guided peripheral intravenous line program. *J Assoc Vasc Access.* 2013;18:45.
  65. Laksonen RP Jr, Gasiewicz NK. Implementing a program for ultrasound-guided peripheral venous access: training, policy and procedure development, protocol use, competency, and skill tracking. *Nurs Clin North Am.* 2015;50(4):771-85.
  66. American College of Emergency Physicians. Emergency ultrasound guidelines. *Ann Emerg Med.* 2009;53(4):550-70.